

# NURS 2092 HEALTH ASSESSMENT FINAL EXAM

Question 1

1.5 out of 1.5 points

When assessing a 2-3 year old child, what is important to consider?

Answers: **Assess least invasive to most invasive.**

Start with examining the ears and mouth.

Make sure to examine the child lying on the exam table.

It's easier to examine the child if the parent is not in the room.

Question 2

0 out of 1.5 points

learnexams

The nurse notes an audible, crunching/grating sound on the client's knee while climbing the stairs. Choose the best term.

Answers: **Crepitus**

:

Bulge sign

Ballottement

Inversion

Question 3



1.5 out of 1.5 points

The nurse palpates the left upper quadrant of abdomen with the knowledge that which organs are located in that area?

Answers Liver and gallbladder.

:

Pancreas and spleen

Large intestine and liver

Left ureter and  
gallbladder

Question 4

1.5 out of 1.5 points

learnexams

Identify which reflex is being tested in this picture.



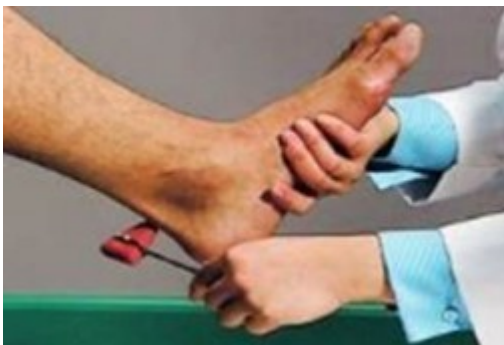

Answers Plantar

:

Patellar

Triceps

Achille's

↓ Question 5

1.5 out of 1.5 points

The clinic nurse assesses the skin of a white client with a diagnosis of psoriasis. The nurse understands that which characteristic is associated with this skin disorder?

Answers Clear, thin nail beds

:

Red-purple raised areas

Oily skin and no episodes of pruritus

Silvery-white scaly patches on the scalp, elbows, knees, and sacral regions

↓ Question 6

1.5 out of 1.5 points

learnexams

"When testing stool for occult blood, the nurse is aware that a false-positive result may occur with:"

Answers a large amount of red meat within the last 3 days.

:

absent bile increased fat

content increased

ingestion of fruit

↓ Question 7

1.5 out of 1.5 points

The nurse is preparing to complete a musculoskeletal examination on a client. Which two assessment techniques would the nurse plan to use during this exam?

Answers    Inspection and percussion

:

Percussion and palpation

Auscultation and percussion

**Inspection and palpation**

↓ Question 8

1.5 out of 1.5 points

While assessing edema on a client's lower leg, the nurse notices a deep imprint of his fingers where the leg was palpated which takes several minutes to resolve. How would the nurse document this finding?

Answers    No edema

:

1+ edema

3+ edema

**4+ edema**

↓ Question 9

1.5 out of 1.5 points

learnexams